Decrease in aorto-mesenteric angle and distance diagnosis and treatment: case report

Hiwa Mohammed Hassan Karkhani^{1*}, Oleg Vladimorovich Galimov¹, Khanov Olegovich Vladislav¹, Bhawna Sharma¹

European Journal of Medical Case Reports

Volume 7(5):96-99

https://doi.org/10.24911/ejmcr/173-1646691420





This is an open access article distributed in accordance with the Creative Commons Attribution (CC BY 4.0) license: https://creativecommons.org/licenses/by/4.0/) which permits any use, Share — copy and redistribute the material in any medium or format, Adapt — remix, transform, and build upon the material for any purpose, as long as the authors and the original source are properly cited. © The Author(s) 2023

ABSTRACT

Background: Wilkie syndrome (WS) is a pathological manifestation caused by an abnormal disorder of the superior mesenteric artery (SMA). It is a branch of the abdominal part of the aorta. As a result, the distal part of the duodenum is compressed between the abdominal aorta, spine, and SMA, which creates a hindrance for the passage of chyme in the duodenum, creating a mechanical obstruction, and thus, gives rise to the WS. It is commonly due to the loss of fatty tissue.

Case Presentation: We hereby discuss the case report of a 28-year-old patient diagnosed with the same at the initial stage of WS. The patient had been suffering from the symptoms of WS since 2018 but wasn't able to identify the disease when he came to our department. Based on the results of abdominal sonography, Computed tomography (CT)-scan with contrast, and angiography, we confirmed the diagnosis of WS. The patient was treated with the duodenojejunostomy (laparoscopic Strong's operation), and after the surgery, the patient was treated symptomatically.

Conclusion: WS is a rare and fatal manifestation that if delayed can cause severe life-threatening complications and even death, but diagnosis in the initial stages, especially with contrast CT/magnetic resonance imaging angiography, and timely management can save the life and prevent fatal complications. WS can be a fatal manifestation if not diagnosed on time, but early and accurate diagnosis can unleash the diseased state of WS, and treatment on time can avoid severe and deadly complications.

Keywords: Wilkie's syndrome, laparoscopic Strong's operation, aorto-mesenteric angle and distance, nutcracker syndrome, case report.

Received: 07 March 2022 Accepted: 21 May 2023 Type of Article: CASE REPORT Specialty: General Surgery

Correspondence to: Hiwa Mohammed Hassan Karkhani

*Department of Surgical Diseases and New Technologies, Bashkir State Medical University, Ufa, Russia.

Email: hewa.karkhani@yandex.ru

Full list of author information is available at the end of the article.

Background

The superior mesenteric artery syndrome (SMAS), also known as Wilkie's syndrome (WS), is a rare pathological condition that involves the horizontal part of the duodenum which is compressed between the superior mesenteric artery (SMA) and abdominal aorta, there can be spine involves in the compression in some cases, which leads to the hindrance for the passage of chyme in the duodenum, creating a mechanical obstruction, causes widening and destruction of intestine and stomach. The SMA supplies the horizontal part of the duodenum, jejunum, ileum, pancreas, and two-third of the transverse colon. The causes of developing SMAS are mostly rapid and excessive weight loss, resulting in the loss of the duodenal fat pad [1-7]. The reduction of the fat pad, therefore, leads to the changes in angle between the abdominal aorta and the SMA, or aorto-mesenteric angle and distance, causing intestinal obstruction. The classic symptoms of acute SMAS include postprandial abdominal pain, nausea, and vomiting. It can be congenital or acquired [7, 8].

The literature data on the frequency of occurrence of WS is widely different and is estimated at 0.1%-0.78% in various studies [9-11]. Various authors write that it is detected in 3%-17% of cases among the causes of chronic ileus and in 0.013%-0.30% of cases with radiological studies of the upper gastrointestinal tract [6, 8, 12]. The combination of chronic ileus with stomach ulcer disease is observed in 25%-75%, with a duodenal ulcer in 31%-39%, with a biliary disease of 8.9%-87.4%, and hyperchlorhydria up to 50% [8, 13, 14]. The ratio of women suffering from WS is two times greater than that of men. In up to 75% of cases, the disease is detected in the age group of 10-30 years. However, this syndrome can be seen in older patients. This pathology is not only a rare disease, but also a frequently unfamiliar situation for many surgeons because the patients can develop life-threatening complications that can lead them to death by up to 33% [8, 11, 15].

Case Presentation

Patient G, a 28-year-old man, was admitted to the surgical department of the Bashkir State Medical University clinic on October 11, 2021, with complaints of postprandial abdominal pain in the epigastric region, which was radiating to his lower back, with belching, bloating, and nausea. He complained of difficulty in breathing and periodic pain behind the sternum associated with meals. The patient also noted progressive weight loss and had a history of Osteochondrosis, left-sided scoliosis, no history of smoking or alcohol, and no allergic reactions. The symptoms of WS first appeared in 2018 and afterward worsened day by day.

The results of the inspection during admission: the height of the patient was 173 cm, weight was recorded 60 kg, the body mass index (BMI) 20 kg/m², and the body temperature was 36.7°C. Heart rate was 74 beats per minute. Blood pressure was 120/75 mmHg. The abdomen was soft during palpation and moderately painful in the epigastric region, and no symptoms of peritoneal irritation were seen. During the auscultation of bowel sounds, the intestinal peristalsis was heard. The kidney punch test was negative. Diuresis was normal.

Diagnosis

Esophagogastroduodenoscopy in dynamics shows hypertrophic and superficial gastritis and gastroduodenal reflux. Therapy was carried out with proton pump inhibitors, after 2 weeks, the signs of aggravation of gastritis went, but the pain persisted. The ultrasound shows increased pneumatization in the intestine. X-ray shows R-signs of gastritis. Echocardiography and Electrocardiography were normal. magnetic resonance imaging of the thoracic vertebra: signs of initial manifestations of degenerative changes in the thoracic spine. Left-sided spondylarthrosis Th4-Th9. The Computed tomography (CT) scan of the abdomen shows a decrease in the aorta-mesenteric angle to 14° (normal 35°-65°) (Figure 1); the distance between these vessels at the origin was 6 mm. (Figure 2a and b). There was a compression of the left renal vein between these vessels: the diameter at the compression level was 0.2-0.3 cm, and the diameter of the veins present more proximally to the origin of the SMA was 1.2 cm. Moderate compression of the lower horizontal part of the duodenum.

These findings show the patient was suffering from SMAS WS with moderate compression of the duodenum and the left renal vein (Nutcracker syndrome).

Course of operation

Laparoscopic Strong operation was performed as it has minimal invasion and with less complications as compared to others, the anastomosis done by laparotomy. As a preoperative preparation, the patient had been given antibiotics for the prevention of postoperative infections, and compression stockings were tied to prevent

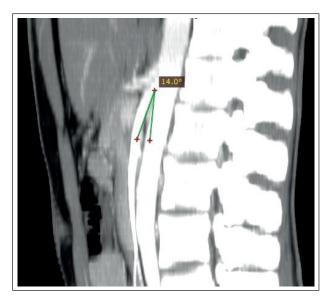

Figure 1. Sagittal section of CT-scan with a contrast of the abdomen (peritoneum and retroperitoneal space) showing a narrowed Aorto-mesenteric angle of 14°.

thromboembolic complications; the compression linen was applied 30 minutes before the operation. A planned operation was carried out under endotracheal anesthesia. Laparocentesis was performed with a paraumbilical trocar of 10 mm. CO₂ insufflation was done at 10-12 mmHg. Under visual control, a laparoscope was introduced, as well as two 5 mm and one 10 mm trocars. During the inspection, there was compression of the duodenum by the SMA. The horizontal part of the duodenum was expanded to 5-6 cm below the ligament of Treitz; the diameter of the small intestine was around 2 cm. The procedure of the Strong operation was performed by mobilizing the horizontal part, by dividing the ligament of Treitz, preparing for the imposition of an anastomosis. A mini laparotomy was performed over an anastomosis overlay area, after which the duodenojejunostomy was done and the compressed portion of the duodenum was released. Hemostasis was controlled. A tubular drain was installed in the abdominal cavity; the abdominal wall was stitched layer by layer, and aseptic dressings were applied. The postoperative period was without complications. Symptomatic drug therapy was carried out; everyday dressing of the postoperative wound with antiseptics was performed. Postoperative ultrasound was done to check free fluid and to know if the symptoms were relieved or not, the intestinal loops were expanded or not; the patient noted an improvement in the state and the relief of pain in the epigastrium; there were no complaints about nausea and vomiting. He was discharged after 9 days of hospitalization in satisfactory condition and advised to have an x-ray of the abdomen after a month, as follow-up routine checkup to see if the symptoms would reoccur. During the inspection, there were no complaints of pain or discomfort, and no clinical signs were seen that were

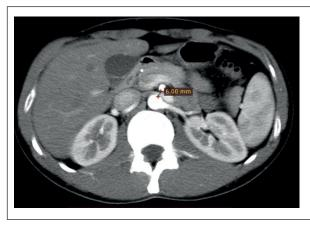

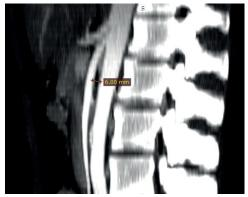

Figure 2. (a) Axial section of CT-scan with a contrast of the abdomen (peritoneum and retroperitoneal space) showing a narrowed aorto-mesenteric distance of 6.0 mm. (b) Sagittal section of CT-scan with a contrast of the abdomen (peritoneum and retroperitoneal space) showing a narrowed aorto-mesenteric distance of 6.0 mm.

present before the operation. After 1 month weight gain was noted up to 61 kg. No anorexia, no signs of postprandial pain, or epigastric tenderness.

Discussion

This pathology is not only a rare disease, but also a frequently unfamiliar situation for many surgeons because patients can develop life-threatening complications, and also this pathological condition is underdiagnosed, proper and high clinical diagnosis is of utmost importance [1-3]. The decrease in distance and the aorto-mesenteric angle can develop not only duodenal hypertension but also renal vein compression, which leads to renal fornical hemorrhage and varicocele, which can lead to reproductive pathologies [4-6]. It can be hard to diagnose at once, but with proper clinical investigations, the diagnosis can be made as in the case above. The treatment of Strong's operation is the surgery of choice done for WS to relieve the obstruction huge success rate of up to 90%, this procedure was chosen because the obstruction was huge and couldn't be managed by conservative treatment, so after the operation there was a reduction in symptoms and pain, and the patient gained weight and increase in BMI by diet change. Conservative therapy or management can be used in acute cases including weight gain, which can be achieved orally or parenterally by focusing the main aim on reconstructing the mesenteric fat pad and increasing the aorto-mesenteric angle. Thus, timely treatment can save the time and life of the patient [3-7]. This case report presents a case of WS followed by Nutcracker syndrome, which gives the medical peer

What is new?

WS can be a fatal manifestation if not diagnosed on time, but early and accurate diagnosis can unleash the diseased state of WS, and treatment on time can avoid severe and deadly complications.

group an open review to treat and diagnose the situation; the diagnosis was done by CT-scan with the combination contrast. The surgical treatment included the Strong's operation with symptomatic therapy; as a result, the patient gained weight, and no signs and symptoms were seen after 1 month, a follow-up routine checkup for the symptoms of the disease.

List of Abbreviations

BMI Body mass index

SMA Superior mesenteric artery

SMAS Ssuperior mesenteric artery syndrome

WS Wilkie syndrome

Conflict of interests

The authors declare that they have no conflict of interest.

Funding

None.

Consent for publication

Informed consent was obtained from the patient to publish this case in a medical journal.

Ethical approval

Ethical approval is not required at our institution for publishing a case report in a medical journal.

Author details

Hiwa Mohammed Hassan Karkhani¹, Oleg Vladimorovich Galimov¹, Khanov Olegovich Vladislav¹, Bhawna Sharma¹

1. Department of Surgical Diseases and New Technologies, Bashkir State Medical University, Ufa, Russia

References

- Karki B, Pun B, Shrestha A, Shrestha PS. Superior mesenteric artery syndrome. Clin Case Rep. 2020;8(11):2295–7. https://doi.org/10.1002/ccr3.3118
- Farina R, Iannace FA, Foti PV, Conti A, Inì C, Libra F, et al. A case of nutcracker syndrome combined with wilkie syndrome with unusual clinical presentation. Am J Case Rep. 2020;21:e922715. https://doi.org/10.12659/ AJCR.922715

- Ryabykh SO, Scryabin EG, Chevzhik VP, Filatov EY. Arteriomesenteric compression of the duodenum as a complication of the surgical correction of typical idiopathic scoliosis: clinical case. Hirurgia Pozvonochnika 2020;17(2):6–14. https://doi.org/10.14531/ss2020.2.6-14
- Hamidi H, Tareq Rahimi M, Maroof S, Ahrar Soroush F. Computed tomography features and surgical treatment of superior mesenteric artery syndrome: a case report. Radiol Case Rep. 2019;14(12):1529–32. https://doi. org/10.1016/j.radcr.2019.09.036
- Yang WL, Zhang XC. Assessment of duodenal circular drainage in treatment of superior mesenteric artery syndrome. World J Gastroenterol. 2008;14(2):303–6. https:// doi.org/10.3748/wjg.14.303
- Haas PA, Akhtar J, Kobylak L. "Compression of the duodenum by the root of the mesentery. Henry Ford Hosp Med J. 1982;30:85–9.
- Hangge PT, Gupta N, Khurana A, Quencer KB, Albadawi H, Alzubaidi SJ, et al. Degree of left renal vein compression predicts nutcracker syndrome. J Clin Med. 2018;7(5):107. https://doi.org/10.3390/jcm7050107
- Warncke ES, Gursahaney DL, Mascolo M, Dee E. Superior mesenteric artery syndrome: a radiographic review. Abdom Radiol (NY). 2019;44(9):3188–94. https://doi. org/10.1007/s00261-019-02066-4
- Bhagirath Desai A, Sandeep Shah D, Jagat Bhatt C, Umesh Vaishnav K, Salvi B. Measurement of the distance and angle between the aorta and superior mesenteric artery on CT scan: values in Indian population in different BMI categories. Indian J Surg. 2015;77(Suppl 2):614–7. https://doi.org/10.1007/s12262-013-0941-1

- Esmat HA, Najah DM. Superior mesenteric artery syndrome caused by acute weight loss in a 16-year-old polytrauma patient: a rare case report and review of the literature. Ann Med Surg (Lond). 2021;65:102284. https://doi.org/10.1016/j.amsu.2021.102284
- Mohtashami A, Chui JN, Law C, Cole-Clark D, Simon R. Postoperative superior mesenteric artery syndrome following appendicectomy: a case report. Int J Surg Case Rep. 2022;90:106629. https://doi.org/10.1016/j. ijscr.2021.106629
- Yan C, Hu ZW, Wu JM, Zhang C, Yan L, Wang ZG. Laparoscopic toupet fundoplication with duodenojejunostomy for the management of superior mesenteric artery syndrome with reflux symptoms. Medicine (Baltimore). 2017;96(3):e5771. https://doi.org/10.1097/ MD.000000000000005771
- Inal M, Unal Daphan B, Karadeniz Bilgili MY. Superior mesenteric artery syndrome accompanying with nutcracker syndrome: a case report. Iran Red Crescent Med J. 2014;16(10):e14755. https://doi.org/10.5812/ ircmj.14755
- Welsch T, Büchler MW, Kienle P. Recalling superior mesenteric artery syndrome. Dig Surg. 2007;24(3):149–56. https://doi.org/10.1159/000102097
- Cicero G, D'Angelo T, Bottari A, Costantino G, Visalli C, Racchiusa S, et al. Superior mesenteric artery syndrome in patients with crohn's disease: a description of 2 cases studied with a novel magnetic resonance enterography (MRE) procedure. Am J Case Rep. 2018;19:431–7. https:// doi.org/10.12659/AJCR.908273

Summary of the case

1	Patient (gender, age)	Male, 28-year old
2	Final diagnosis	Superior mesenteric artery syndrome
3	Symptoms	postprandial abdominal pain in the epigastric region, which was radiating to the lower back, belching, bloating, and nausea
4	Medications	Strong's operation and symptomatic therapy
5	Clinical procedure	Laparoscopic Strong's operation and anastomosis done by laparotomy.
6	Specialty	General surgery